# HISTOARCHITECTURE OF MENISCI OF STIFLE JOINT IN PRE AND POSTNATAL STAGES OF BUFFALO (*BUBALUS BUBALIS*)

Bharath Kumar M.L.<sup>1,\*</sup>, Pramod Kumar D.<sup>2</sup> and Rajendranath N.<sup>3</sup>

#### ABSTRACT

Menisci is a fibrocartileginous structure made of dense regular connective tissue and organized into different layers as age advanced along with cellularity of chondrocytes which made it fragile in older age group of animlas and hence laminitic. Group 1 specimens had more of short wavy collagen bundles which reorganized into bundles in other groups. Group 3 had more of thick bundles and in Group 4 chondrocytes of dense cellularity was observed.

**Keywords**: *Bubalus bubalis*, menisci, stifle joint, pre-natal, post-natal, buffalo, chondrocytes, fibrocartilage

# **INTRODUCTION**

Stifle joint a composite, complicated special joint constituted by a special structures like patellar tendons, menisci etc. having an outstanding role in locomotion of animals. Menisci, C shaped fibrocartilage gives an additional support between the two incongruent articular surfaces of tibia and femur.

Wear and tear of Menisci are the most common problems in human populations for which surgical intervention is needed. Most commonly, overuse, age, and traumatic injuries cause structural damage to the menisci and stifle that may limit its function. Amongst animals especially in buffalo which has major share of GDP of Indian economy has least anatomical study regarding menisci. Hence thorough knowledge of histoarchitecture of menisci from prenatal to postnatal stages of buffalo is aimed in this present study.

## **MATERIALS AND METHODS**

Intact stifle joint specimens of twenty four apparently healthy buffaloes and fetuses were procured. Aging of the post natal specimens was done by carefully noting the dentition pattern of the slaughtered animals as per FAO (1994). In case of prenatal specimens the CVRL (Curved Crown Rump length) of the foetus was measured and the approximate age was estimated by employing the formula given by Soliman (1975) *i.e.*,  $Y = 73.544\pm2.256$  X (if CVRL is > 20 cm).The

<sup>1</sup>Department of Veterinary Anatomy, Bangalore, Karnataka Veterinary Animal and Fisheries Science University, Bidar, India, \*E-mail: bharathkumarml@gmail.com

<sup>2</sup>Department of Veterinary Anatomy, College of Veterinary Sciences, Rajendranagar, Sri PV Naramsimha Rao Telangana State University for Veterinary, Animal and Fishery Science, Hyderabad, India <sup>3</sup>Department of Veterinary Anatomy, College of Veterinary Sciences, Korutla, Sri PV Naramsimha Rao Telangana State University for Veterinary, Animal and Fishery Science, Hyderabad, India collected specimens were divided into four groups. Group 1 (prenatal) Group 2 (0 to 3 years) Group 3 (3 to 6 years) Group 4 (> 6 years). The menisci tissue pieces were collected and fixed in 10% NBF (Singh and Sulochana, 1997) for routine paraffin processing technique and cryosection with sections of 6 to 8  $\mu$ m and subjected to the staining methods like H and E staining, Van Gieson's technique for collagen fibers (Luna, 1970) and Masson's Trichrome for metachromasia of cartilage matrix and collagen fiber differentiation (Singh and Sulochana, 1997).

#### **RESULTS AND DISCUSSION**

The menisci of stifle joint of buffalo in prenatal stages (Group 1) were primarily dense connective tissue made up of collagen fibres. In early stage fetuses, longitudinal sections of menisci revealed collagen fibres in cross sections close to the inner edge (Figure 1) along with short wavy fibres. Its outer edge was covered by liberal amounts of loose connective tissue (LCT) with plenty of blood vessels (Figure 2). The bulk part of the meniscus consisted of wavy bundles of collagen arranged loosely in circular profile and inter laced with fibrocytes and small thin capillaries. Outer LCT contained large veins, numerous small arterioles and capillaries surrounded by fibroblasts (Figure 2).

In late prenatal stage the menisci were well developed with bundles of tightly packed wavy collagen fibres along with fibrocytes (Figure 3). In cross sections thin connective tissue lined the surface below which densely stained nuclei were seen. Connective tissue septae made up longitudinal collagen fibres extended into the interior of the meniscus partitioning the collagen fibres into bundles. Within the bundles cross sections of collagen fibres were observed intermingled with elliptical dense nuclei of fibrocytes (Figure 4).

In post natal Groups 2 and 3 basic microarchitecture of menisci was similar with prenatal groups except that the collagen fibres were thicker, matured and arranged in tightly packed thick bundles (Figure 5). In longitudinal sections connective tissue divided the wavy collagen fibers into multiple short bundles which were abruptly cut off and populated with small chondrocytes and fibrocytes (Figure 6). The latter cells located between the collagen bundles had elongated cytoplasmic processes. Chondrocytes were observed in wide expanse of connective tissue within the meniscus in Groups 3 and 4 (Figure 7 and 8). In last group menisci thick longitudinal bundles of collagen fibres divided the cross sectional profiles of collagen (Figure 8). These observations are in accordance with the histogical features of menisci described by Hifny et al., (2012a) in adult buffalo, Cheriveret al. (2009) in humans and domestic animals and Kawamura et al. (2003); McDermott et al. (2010); Sun et al. (2012) in humans.

Meniscular fibrocartilage described by Shaw and Martin (1962) comprised dense bundles of collagenous fibers oriented predominantly along their long axis with interlacing. They observed that free margin of meniscus had hyaline cartilage with obvious presence of fibers but elsewhere cartilage was seen in small groups between fibers which decreased towards outer margin. They referred ossification areas as ossicles or lunulae which were uncommon in man and higher orders, but was seen in rodents and guinea pigs. Such lunulae were absent in this study.

Histological features described in ovine menisci by Meller *et al.* (2009) revealed three zones *viz.*, red-red zone, intermediate or red-white

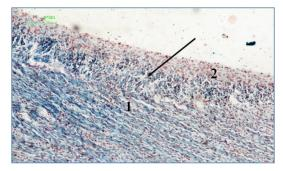

Figure 1. LS of menisci of Group 1 specimen aged189 days (CVRL 51.2 cm) showing superficial part (1) with short wavy collagen fibers in cross (2) Masons Trichrome 10X.

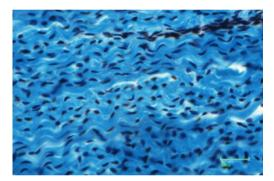

Figure 3. LS of menisci of late prenatal specimen aged 224 days (CVRL 67.6 cm) showing packed wavy collagen fibers. Masons Trichrome 20X.



Figure 5. LS of menisci of Group 3 showing collagen fibers in multiple short bundles populated with fibrocytes and chondrocytes Masons Trichrome 20X

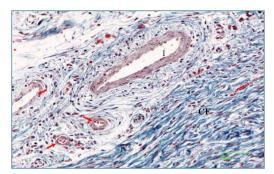

Figure 2. LS of outer surface of menisci of Group 1 aged 189 days (CVRL 51.2 cm) showing well developed connective tissue, blood vessels and capillaries. Masons trichrome 10X.

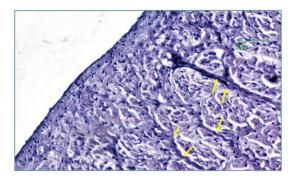

Figure 4. TS of menisci of Group 2 showing bundles of collagenfibers separated by well-developed connective tissue H and E 5X.

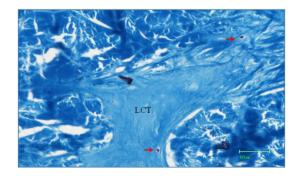

Figure 6. TS of menisci of Group 4 showing wide connective tissue in between bundles filled with chondrocytes. Masons Trichrome 20X.

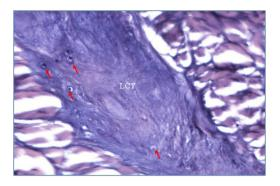

Figure 7. TS of menisci of Group 4 showing wide connective tissue in between bundles filled with chondrocytes. H and E 20X.

zone and the inner white-white zone of which former was rich in blood vessels in the periphery with circumferential fibre bundles and little ground substance which continued the intermediate or redwhite zone with fewer blood vessels, increased ground substance and radial and circumferentially arranged collagen bundles. Innermost whitewhite zone devoid of blood vessels featured few fibres and loosely scattered cells embedded in extra cellular matrix composed mainly of ground substance. They noticed that blood vessel density was highest in one week old sheep which decreased with age. Difference between age groups was not much with respect to cellularity, fiber arrangement and cell morphology except for a slight decrease in cellularity from 1<sup>st</sup> to 18<sup>th</sup> week-old sheep.

The above description is in complete agreement with the findings in this study where in early stage fetal menisci revealed liberal amounts of loose connective tissue, few fibres and plenty of blood vessels in outer edge. Bulk part of the meniscus consisted of wavy bundles of collagen arranged in circular profile and inter laced with fibrocytes and small thin capillaries. Inner edge of menisci consisted short wavy collagen fibres

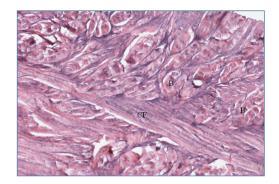

Figure 8. TS of menisci of Group 4 showing thick longitudinal bundle traversing cross section bundles of collagen. H and E 10X.

in cross sections with many fibroblasts. Outer and inner edges and bulk of menisci correspond to redred zone, white-white zone and intermediate or red–white zone respectively reported by Meller *et al.* (2009).

## CONCLUSION

Menisci was made up of dense collagen fibers of connective tissue with gradual increase in their size as age advanced. Menisci can be recognized into three distinct regions and chondrocytes population was more in aged specimens compared to more chondroblasts in Group 1 specimens implying fragile and impervious nature which may be the root cause in lameness of the animals.

#### REFERENCES

Chevrier, A., M. Nelea, B.M. Hurting, D.C. Hoemann and D.M. Buschmann. 2009. Meniscus structure in human, sheep andrabbit for animal models of meniscus repair. J. Orthop. Res., **102**: 1197-1203.

- Food and Agriculture Organization, FAO. 1994. Cattle, sheep, goats and buffalo: How to age sheep, goats, cattle and buffalo, p. 1-51. *In A Manual for Primary Animal Health Care Worker*.
- Kawamura, S., K. Lotito and A.S. Rodeo. 2003. Biomechanics and healing response of the meniscus. Oper. Techn. Sport. Med., 11(2): 68-76.
- McDermott, I.D., S.D. Masouros, A.M.J. Bull and A.A. Amis. 2010. Anatomy 1.2. *In* Beaufils, P. and R. Verdonk (eds.) *The Meniscus*. Sprimger, Heidelberg, Germany. 408p.
- Meller, R., F. Schiborra, G. Brandes, K. Knobloch, T. Tschernig, S. Hankemeier, C. Haasper, A. Schmiedl, M. Jagodzinski, C. Krettek and E. Willbold. 2009. Postnatal Maturation of tendon, cruciate ligament, meniscus and articular cartilage: A histological study in sheep. *Annals of Anatomy*, **191**: 575-585.
- Shaw, N.E. and B.F. Martin. 1962. Histological and histochemical studies on mammalian knee joints tissues. J. Anat., 96(3): 359-373.
- Singh, U.B. and S. Sulochana. 1997. Hand Book of Histological and Histochemical Techniques. Manual of Histological Staining Methods of the Armed Forces Institute of Pathology, 3<sup>rd</sup> ed. Mc Graw Hill Book Company, New York, USA. p. 38-163.
- Soliman, M.K. 1975. Studies on the physiological chemistry of allantoic and amniotic fluids of buffaloes at various periods of pregnancy. *Indian Vet. J.*, **52**: 106-112.
- Sun, Y., R.D. Mauerhan, S.J. Kneisl, J.H. Norton, N. Zinchenko, J. Ingram, Jr.N.E. Hanley and E.H. Gruber. 2012. histological examination of collagen and proteoglycan

changes in osteoarthritic menisci. *The Open Rheumatology Journal*, **6**: 24-32.